

Irregular clot



1030 Eskdale Road, Winnersh Triangle, Wokingham, RG41 5TS

bd.com/en-uk

© 2018 BD. BD and the BD Logo are trademarks of Becton, Dickinson and Company.



Contrast media



1030 Eskdale Road, Winnersh Triangle, Wokingham, RG41 5TS

bd.com/en-uk

© 2018 BD. BD and the BD Logo are trademarks of Becton, Dickinson and Company.



Fibrin mass



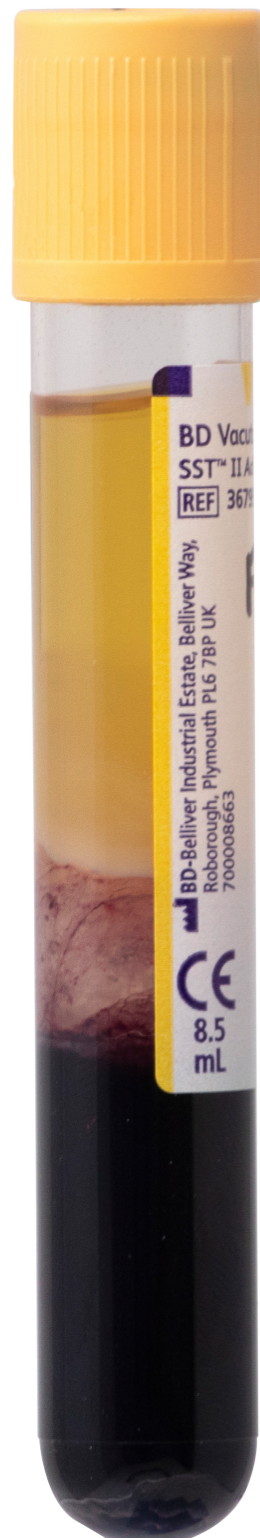

1030 Eskdale Road, Winnersh Triangle, Wokingham, RG41 5TS

bd.com/en-uk

© 2018 BD. BD and the BD Logo are trademarks of Becton, Dickinson and Company.



Gel globules



1030 Eskdale Road, Winnersh Triangle, Wokingham, RG41 5TS

bd.com/en-uk

© 2018 BD. BD and the BD Logo are trademarks of Becton, Dickinson and Company.



Gel smearing



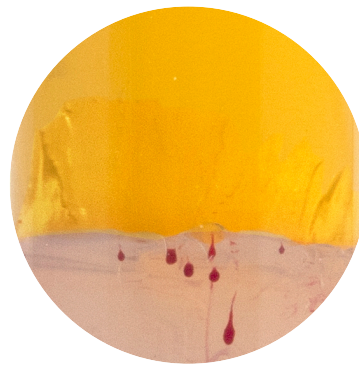

1030 Eskdale Road, Winnersh Triangle, Wokingham, RG41 5TS

bd.com/en-uk

© 2018 BD. BD and the BD Logo are trademarks of Becton, Dickinson and Company.



Good samples

serum

plasma



1030 Eskdale Road, Winnersh Triangle, Wokingham, RG41 5TS

bd.com/en-uk

© 2018 BD. BD and the BD Logo are trademarks of Becton, Dickinson and Company.



Grossly
icteric



1030 Eskdale Road, Winnersh Triangle, Wokingham, RG41 5TS

bd.com/en-uk

© 2018 BD. BD and the BD Logo are trademarks of Becton, Dickinson and Company.



Haemolysis

trace

moderate

gross



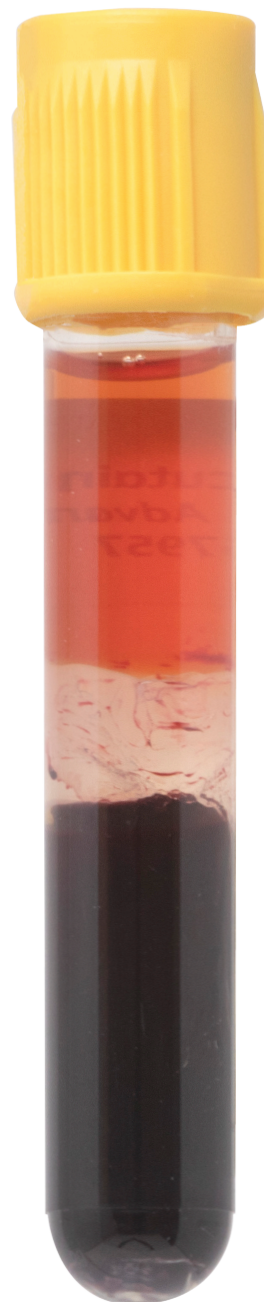

1030 Eskdale Road, Winnersh Triangle, Wokingham, RG41 5TS

bd.com/en-uk

© 2018 BD. BD and the BD Logo are trademarks of Becton, Dickinson and Company.



Incomplete gel



1030 Eskdale Road, Winnersh Triangle, Wokingham, RG41 5TS

bd.com/en-uk

© 2018 BD. BD and the BD Logo are trademarks of Becton, Dickinson and Company.



Grossly
lipaemic



1030 Eskdale Road, Winnersh Triangle, Wokingham, RG41 5TS

bd.com/en-uk

© 2018 BD. BD and the BD Logo are trademarks of Becton, Dickinson and Company.



Serum under gel



1030 Eskdale Road, Winnersh Triangle, Wokingham, RG41 5TS

bd.com/en-uk

© 2018 BD. BD and the BD Logo are trademarks of Becton, Dickinson and Company.



Unusual gel barrier formation



1030 Eskdale Road, Winnersh Triangle, Wokingham, RG41 5TS

bd.com/en-uk

© 2018 BD. BD and the BD Logo are trademarks of Becton, Dickinson and Company.



Fibrin strand



1030 Eskdale Road, Winnersh Triangle, Wokingham, RG41 5TS

bd.com/en-uk

© 2018 BD. BD and the BD Logo are trademarks of Becton, Dickinson and Company.

